

EP-167

**VRAM 중심 재건 전략을 넘어:
골반 장기 적출술 후 골반부
재건을 위한 단계적 알고리즘**
(Beyond the VRAM-First Paradigm:
A stepwise Algorithm for Pelvic Area
Reconstruction After Pelvic Exenteration)



가톨릭중앙의료원
성빈센트병원

김지연



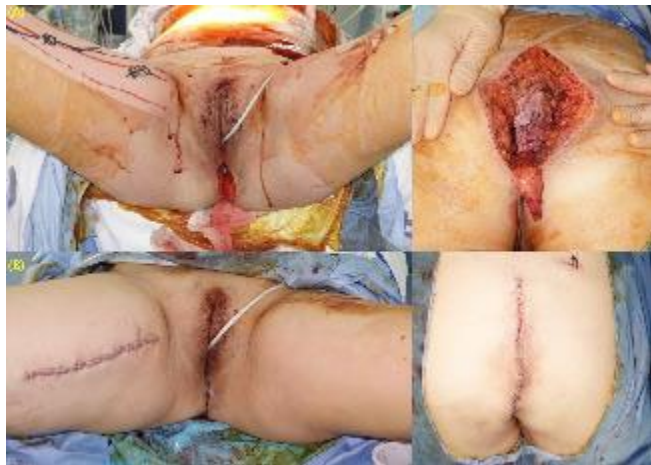

Figure. 2

Case: small to moderate pelvic floor defect
(A) Intraoperative pelvic defect after pelvic exenteration
(B) Reconstruction using unilateral gracilis muscle flap, immediate postoperative appearance



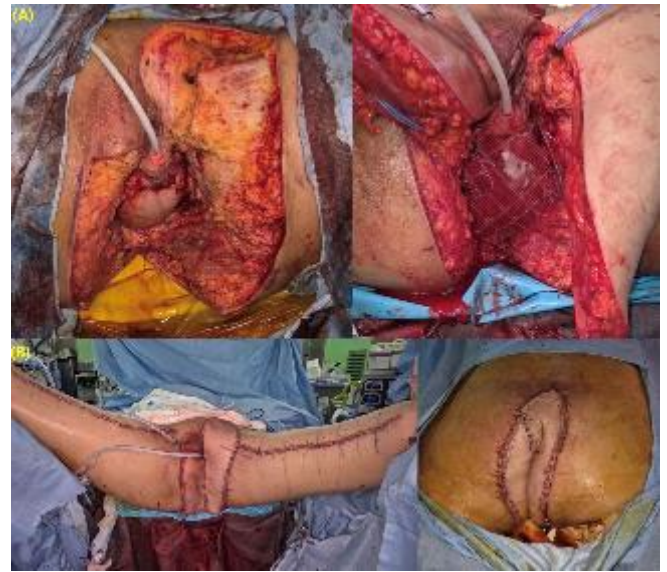

Figure. 3

Case: large pelvic floor defect
(A) Intraoperative pelvic defect after pelvic exenteration
(B) Reconstruction using bilateral gracilis muscle flap, immediate postoperative appearance



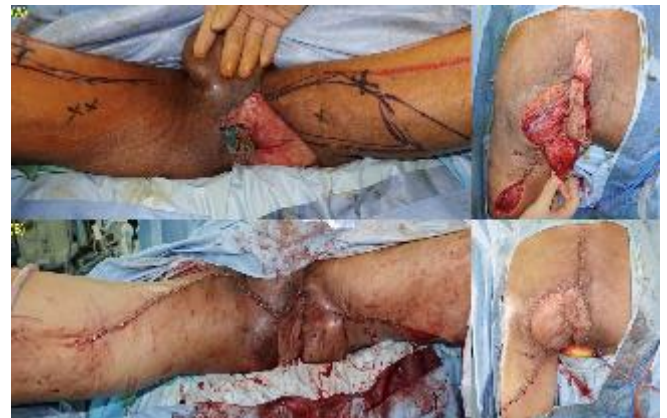

Figure. 4

Case: small to moderate pelvic floor defect with ischial skin defect
(A) Intraoperative pelvic defect after pelvic exenteration
(B) Reconstruction using unilateral gracilis muscle flap and transpositional pedicled PAP FC flap coverage, immediate postoperative appearance